Skeletal Anatomy (male): lateral view



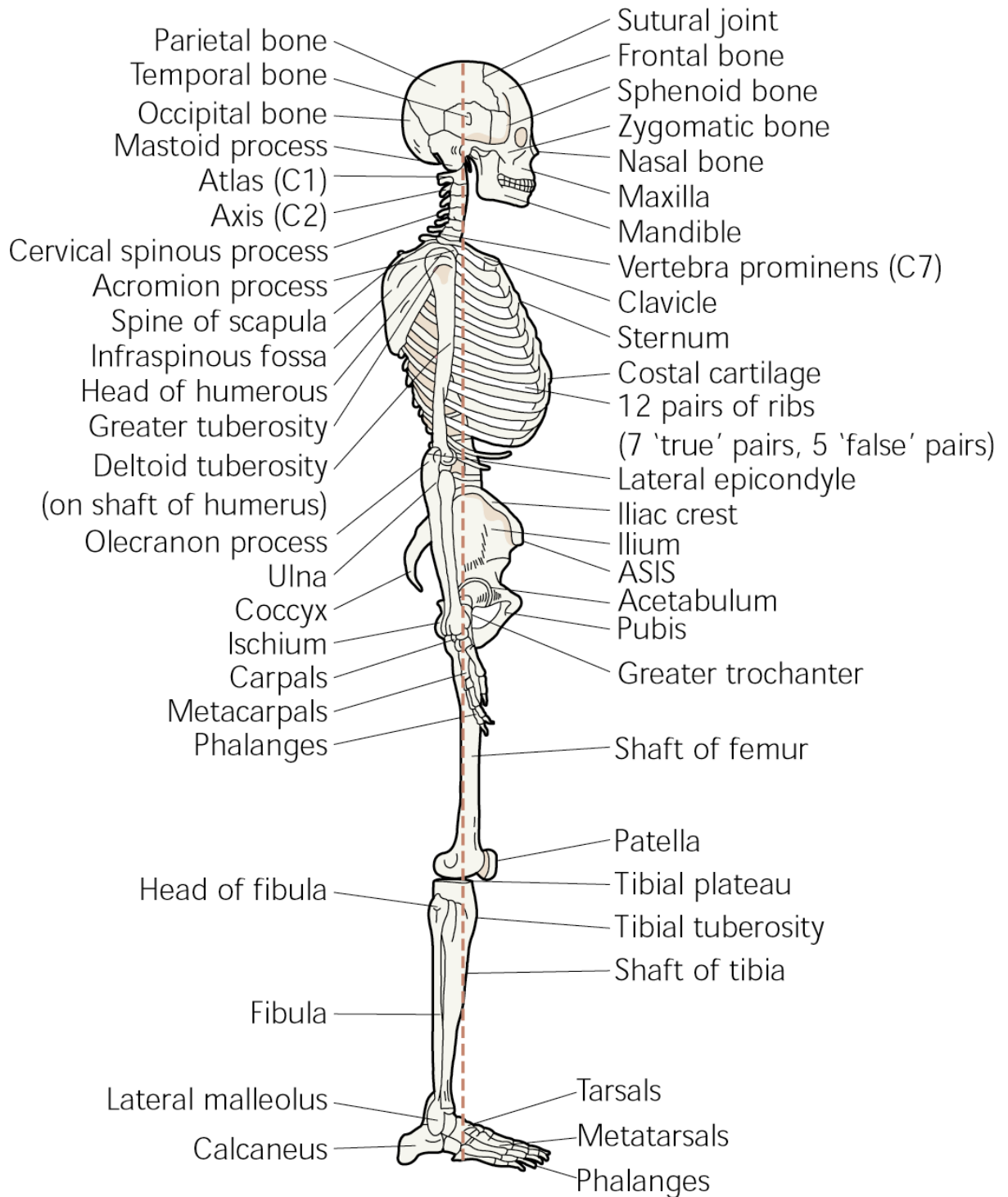

Skeletal Anatomy (male): lateral view (without labels)



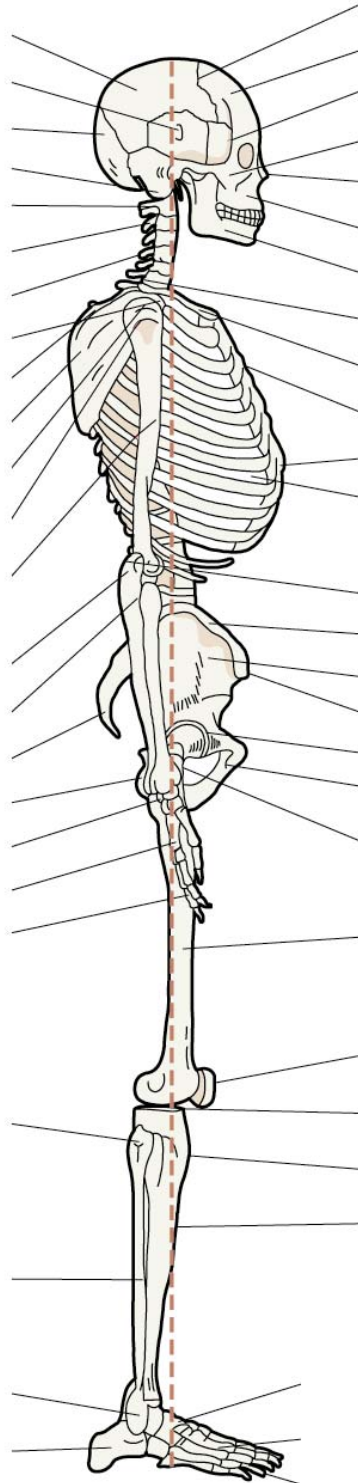

rs)