Skeletal Anatomy (male): posterior view



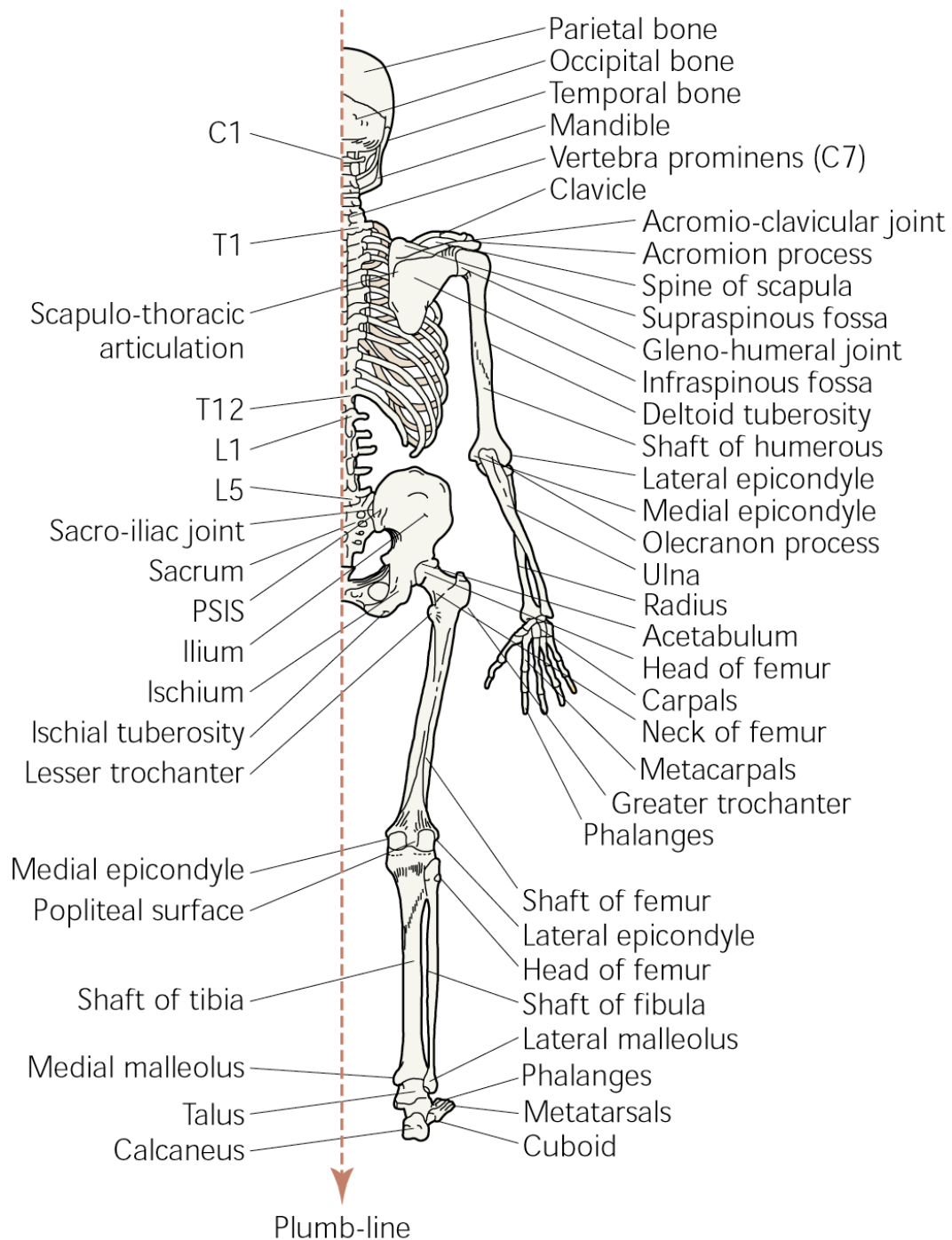

Skeletal Anatomy (male): posterior view (without labels)

