Skeletal anatomy (male): anterior view



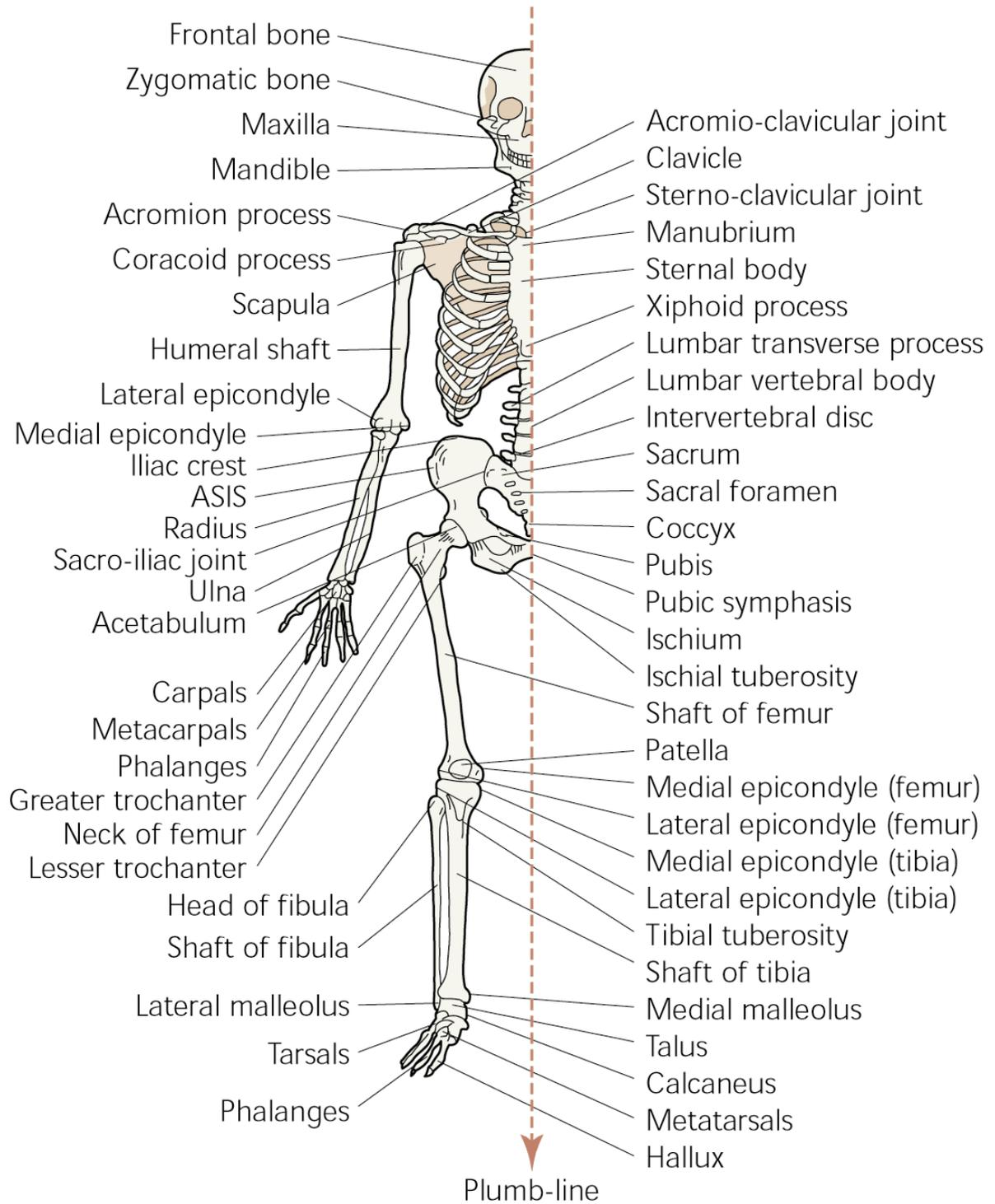

Skeletal anatomy (male): anterior view (without labels)

